# Primary Pure Keratinising Squamous Cell Carcinoma: A Rare Malignancy with Aggressive Behaviour

MANSI CHANDNA<sup>1</sup>, LEELA PANT<sup>2</sup>, MALINI GARG<sup>3</sup>, GARIMA SINGH<sup>4</sup>, SOMPAL SINGH<sup>5</sup>

## **ABSTRACT**

Primary well differentiated keratinising Squamous Cell Carcinoma (SCC) is a rare gall bladder malignancy accounting for 3.3% of all gall bladder carcinomas. Here we present a case of a 70-year-old female with complaints of dyspepsia and right upper quadrant pain for 3 months. Ultrasonography showed gall stones along with thickened and irregular gall bladder wall. Grossly an exophytic growth was noted involving large part of the body of gall bladder. Histological features were of well differentiated SCC with extensive keratinisation involving full thickness of the wall. No glandular component was seen. Metastasis from other primary was ruled out after thorough work-up. SCC of gall bladder has an infiltrative growth pattern and behaves aggressively. Early diagnosis plays the most important role in increasing the survival.

Keywords: Adenosquamous, Chronic cholecystitis, Gall bladder carcinoma

# **CASE REPORT**

A 70-year-old female presented with clinical symptoms of dyspepsia and right upper quadrant pain for 3 months. On examination, patient had mild pallor and icterus and no lymphadenopathy. Mild tenderness was present on abdominal palpation but no palpable lump was found. Ultrasonography revealed gall stones along with thickened and irregular gall bladder wall. During the open cholecystectomy procedure, gall bladder was enlarged, hard and was not adherent to any of the adjacent tissue. Liver and extra hepatic biliary tree appeared normal. No lymph nodes were detected.

Grossly the gall bladder was enlarged measuring11x5x4cm. External surface was congested. No mass was seen externally. On cutting open, gall bladder wall was irregularly thickened with an exophytic grey white tumour filling the entire body of the gall bladder

measuring 7x5x4cm. A single stone was present at the fundus and the rest of the mucosa appeared atrophic [Table/Fig-1].

Microscopic examination revealed a well differentiated, extensively keratinising SCC, invading full thickness of the gall bladder wall and reaching up to serosa but not crossing it [Table/Fig-2,3]. Many keratin pearls and intercellular bridges were demonstrated [Table/Fig-4]. Angiolymphatic invasion was present. Atrophic mucosa showed squamous metaplasia at places [Table/Fig-5]. Resected margin of cystic duct was free of tumour. Even after extensive sampling, no evidence of glandular differentiation was seen histopathologically. Special stains for mucin also failed to demonstrate any glandular differentiation. Metastasis from any other site was excluded after extensive work up. Thus, a diagnosis of pure keratinising SCC of gall bladder was given. On follow up, no residual tumour was found.

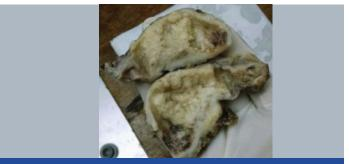

[Table/Fig-1]: Cut surface of gall bladder showing grey white exophytic mass occupying the body with thickened gall bladder wall.

## DISCUSSION

Gall bladder carcinoma is more commonly seen in older females with adenocarcinoma being the most common gall bladder malignancy [1]. SCC of the gallbladder is a rare gall bladder neoplasm accounting for about 12.7% of all cases [1-4]. It includes both adenosquamous and pure squamous cell carcinomas. Pure SCC is even less common subtype with a incidence of 0-3.3% [1-4]. Gall bladder cancer usually presents with vague symptoms which are indistinguishable from those associated with cholelithiasis: abdominal pain, jaundice, anorexia, nausea and vomiting. The majority of patients are diagnosed at an advanced, surgically unresectable, stage, and the mean 5-year survival for these patients

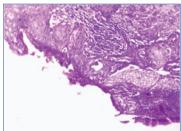

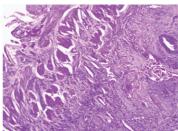

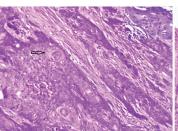

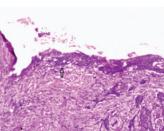

[Table/Fig-2]: Photomicrograph showing well differentiated SCC replacing the normal glandular mucosa of gall bladder. (H&E;40X).

[Table/Fig-3]: Photomicrograph showing islands of SCC invading the wall of gall bladder. (H&E;40X).

[Table/Fig-4]: Photomicrograph showing keratohyaline pearls and dyskeratotic cells. (H&E;100X) Inset shows intercellular bridges in well differentiated SCC. (H&E; X400).

[Table/Fig-5]: Photomicrograph showing squamous metaplasia of glandular epithelium giving rise to SCC. (H&E;40X).

remains less than 10% [5]. The overall prognosis of all gall bladder Carcinomas showing squamous differentiation is worse than that of adenocarcinomas.

Squamous differentiation is very rarely seen in gall bladder neoplasm and is present mostly as a secondary component in adenocarcinomas [6-8]. SCC of gallbladder is seen beyond fifth decade of life, with an obvious female predominance in the ratio of 3:1 [9,10]. Right hypochondrial pain is the most common presenting complaint occurring in 2/3rd of the patients which is followed by right hypochondrial mass and jaundice [11]. As the presentation is ill defined most patients are not suspected to have cancer, and instead undergo cholecystectomy with the diagnosis of chronic cholecystitis.

Microscopically, characteristic features of pure SCC are prominent keratinization, with abundant keratohyaline pearls, dyskeratotic cells and central deposition of dense keratin material within the infiltrative nests [1]. Present case also showed all these features.

The literature says that SCC shows trends for being locally advanced (pT2, pT3 and pT4) carcinoma and have a tendency to spread locally, especially to liver, at the time of diagnosis [6,8,12,13]. But the overall incidence of lymph node metastasis is lower than ordinary gallbladder adenocarcinoma. In the present case, tumour mass was limited to the gall bladder. The malignant cells were seen reaching up to the serosa but were not crossing it. There was no evidence of tumour in any of the adjacent tissue or lymph nodes.

SCC of the gallbladder is thought to arise from the basal cell layer of the epithelium. The aetiopathogenesis of SCC of gallbladder is difficult to determine. It is hypothesised that SCC of gall bladder arise from malignant transformation of heterotopic squamous epithelium. Others say there is malignant transformation of metaplastic squamous epithelium, while few studies propose squamous metaplasia of adenocarcinoma [9,10]. Our case also showed the presence of squamous metaplasia of the adjacent mucosa, thus favouring metaplasia-dysplasia-carcinoma sequence.

In a study of 606 gallbladder carcinomas by Roa et al., 34 cases had squamous differentiation with only 1% pure SCC. The female to male ratio of SCC was found similar to adenocarcinoma i.e., 3.8%. The mean age of presentation of SCC was 65 years with only 13% of patients suspected with carcinoma preoperatively [1]. All pure SCC had prominent keratinisation. They reported that the survival of patients with SCC/adenosquamous carcinomas was significantly worse than that of stage-matched advanced gallbladder adenocarcinoma cases [1].

Kalayarasan R et al., studied the differences between SCC and adenocarcinoma of gall bladder. They concluded that SCC present with a larger tumor size, a higher incidence of adjacent tissue involvement and less common nodal involvement [14].

Song HW et al., studied 411 gall bladder carcinomas and found that only 10 cases were of pure SCC. Mean age of presentation was 61.4 years and most common complaint was abdominal pain. Majority of the cases were pT4 stage and also had higher nodal metastases. Prognosis was poorer in SCC than the stage matched adenocarcinoma [15].

SCC of gall bladder is aggressive tumours with a poor outcome. The extent of tumour in-vasion at the time of diagnosis is the most important parameter in determining survival. Cholecystectomy is curative in T1 stage. Radical resection is the mainstay of treatment for patients with locally invasive SCC and offers the only chance for cure. Adjuvant postoperative chemotherapy and radiotherapy may be used; although their results are inconsistent and only palliative [9,10]. Early diagnosis is the most important parameter for improving the survival indices among the patients with SCC of the gallbladder.

# **CONCLUSION**

Primary pure SCC of gall bladder is a rare pathological entity with vague clinical presentation. These are aggressive tumors which present at higher stage. Clinicians and pathologist should be aware of this subtype of gall bladder carcinoma to enable early detection and a better outcome in patients.

## **ACKNOWLEDGEMENT**

We would like to thank our technical staff Mrs Sadhna Kapoor, Mrs Satinder Kaur and Mrs Pushpa Negi for their help.

## REFERENCES

- [1] Roa JC, Tapia O, Cakir A, et al. Squamous cell and adenosquamous carcinomas of the gallbladder: clinicopathological analysis of 34 cases identified in 606 carcinomas. *Mod Pathol.* 2011;24:1069-78.
- [2] Rekik W, Ben Fadhel C, et al. Case report: primary pure squamous cell carcinoma of the gallbladder. *Journal of Visceral Surgery*. 2011;148(2):149-51.
- [3] Soyama A, Tajima Y, Kuroki T, et al. Radical surgery for advanced pure squamous cell carcinoma of the gallbladder: report of a case. *Hepatogastroenterology*. 2011;58(112):2118-20.
- [4] Waisberg J, Bromberg SH, Franco MIF, et al. "Squamous cell carcinoma of the gallbladder. Sao Paulo Medical Journal. 2001;119(1):43.
- [5] Neil D. Theise. Liver and Gallbladder. In: Vinay Kumar, Abul K. Abbas, Jon C. Aster, editors. Robbins and Cotran Pathologic Basis of Disease. 9th ed. Canada: Elsevier; 2015, pp. 820-81.
- [6] Chan KM, Yu MC, Lee WC, et al. Adenosquamous/ squamous cell carcinoma of the gallbladder. *J Surg Oncol*. 2007;95:129–34.
- [7] Mingoli A, Brachini G, Petroni R, et al. Squamous and adenosquamous cell carcinomas of the gallbladder. J Exp Clin Cancer Res. 2005;24:143–50.
- [8] Lada PE, Taborda B, Sanchez M, et al. Adenosquamous and squamous carcinoma of the gallbladder. Cir Esp. 2007;81:202–06.
- [9] Karasawa T, Itoh K, Komukai M, et al. Squamous cell carcinoma of gallbladder. Report of two cases and review of the literature. Acta Pathol Jpn. 1981;31:299–308.
- [10] Hanada M, Shimizu H, Takami M. Squamous cell carcinoma of the gallbladder associated with squamous metaplasia and adenocarcinoma in situ of the mucosal columnar epithelium. Acta Pathol Jpn. 1986;36:1879–86.
- [11] Kamat R, Pandya JS, Jashnani K, et al. Primary squamous cell carcinoma of gallbladder presenting as empyema. Bombay Hospital Journal. 2001;43:447-48.
- [12] Kondo M, Dono K, Sakon M, et al. Adenosquamous carcinoma of the gallbladder. Hepatogastroenterology. 2002;49:1230–34.
- [13] Saito A, Noguchi Y, Doi C, et al. A case of primary adenosquamous/squamous cell carcinoma of gallbladder directly invaded duodenum. *Hepatogastroenterology*. 1999;46:204–07.
- [14] Kalayarasan R, Javed A, Sakhuja P, et al. Squamous variant of gallbladder cancer: is it different from adenocarcinoma? Am J Surg. 2013;206(3):380-85.
- [15] Song HW, Chen C, Shen HX, et al. Squamous/adenosquamous carcinoma of the gallbladder: Analysis of 34 cases and comparison of clinicopathologic features and surgical outcomes with adenocarcinoma. J Surg Oncol. 2015;112(6):677-80.

## PARTICULARS OF CONTRIBUTORS:

- 1. Senior Resident, Department of Pathology, North Delhi Municipal Corporation Medical College & Hindu Rao Hospital, Delhi, India.
- 2. Medical Superintendent, Kasturba Hospital, New Delhi, India.
- 3. DNB Student, Department of Pathology, North Delhi Municipal Corporation Medical College & Hindu Rao Hospital, Delhi, India.
- 4. Senior Resident, Department of Pathology, North Delhi Municipal Corporation Medical College & Hindu Rao Hospital, Delhi, India.
- 5. Specialist, Department of Pathology, Hindu Rao Hospital, Delhi, India.

## NAME, ADDRESS, E-MAIL ID OF THE CORRESPONDING AUTHOR:

Dr. Mansi Chandna,

Senior Resident, Department of Pathology, North Delhi Municipal Corporation Medical College & Hindu Rao Hospital, Delhi-110007, India.

E-mail: chandnamansi@gmail.com

FINANCIAL OR OTHER COMPETING INTERESTS: None.

Date of Submission: May 16, 2016 Date of Peer Review: Jun 06, 2016 Date of Acceptance: Jul 08, 2016 Date of Publishing: Sep 01, 2016